Myricetin Decreases Ovarian and Lung Tissue Injury Induced by Ovarian Torsion-Detorsion: A Biochemical Study

Yunus Emre Topdağı,¹
Ayhan Tanyeli,²
Fazile Nur Ekinci Akdemir,³
Ersen Eraslan,⁴
Mustafa Can Güler²

¹Department of Gynecology and Obstetrics, Sanko University Faculty of Medicine, Gaziantep, Turkey ²Department of Physiology, Atatürk University Faculty of Medicine, Erzurum, Turkey ³Department of Nutrition and Dietetics, Ağrı İbrahim Çeçen University High School of Health, Ağrı, Turkey ⁴Department of Physiology, Bozok University Faculty of Medicine, Yozgat, Turkey

> Submitted: 01.04.2020 Accepted: 25.07.2020

Correspondence: Mustafa Can Güler, Atatürk Üniversitesi Tıp Fakültesi Fizyoloji Anabilim Dalı, Erzurum, Turkey E-mail: mcanguler@yahoo.com



Keywords: Lung; myricetin; ovarian torsion detorsion; ovary; rat.



This work is licensed under a Creative Commons Attribution-NonCommercial 4.0 International License

INTRODUCTION

Ovarian torsion (OT) describes a condition when the ovary and its vascular peduncle become twisted around the suspensory ligament axis. This circumstance represents almost 3% of gynecological emergencies.^[1] Vomiting, acute pelvic pain, and nausea are common symptoms.^[2] It is particularly important and most frequently seen in women during their child-bearing years.^[3] OT, also known as adnexal torsion, requires urgent gynecological surgery. Although it is most often observed in mature women, OT may also occur in prepubertal and postmenopausal women.^[4] Various factors, including cytokines, reactive oxygen species (ROS), inflammation, and neutrophil activation, have a role in the pathogenesis of ischemia reper-

ABSTRACT

Objective: This study was designed to examine the effects of myricetin (Myr) on ovarian and lung tissue in rats with induced torsion-detorsion (TD) of bilateral ovaries to determine the potential to reduce oxidative damage.

Methods: The study group comprised 32 female Wistar albino rats randomly allocated to 4 groups: sham, ovarian TD, Myr/25 (25 mg/kg dose of Myr+TD), and Myr/50 (50 mg/kg dose of Myr+TD).

Results: The total oxidant status (TOS), malondialdehyde (MDA) level, oxidative stress index (OSI), and myeloperoxidase (MPO) activity in both ovarian and lung tissues increased significantly in the ovarian TD group compared with the sham group, while the superoxide dismutase (SOD) and total antioxidant status (TAS) values decreased in the same group. In contrast, the SOD level increased, while MPO activity, the TOS, the OSI, and the MDA level decreased significantly in the Myr/25 and Myr/50 groups.

Conclusion: Myr demonstrated protection against lung and ovarian tissue injury in induced-TD experimental rats.

> fusion (I/R) injury.^[5] The reperfusion stage causes much more tissue damage than the ischemic phase.^[6] Numerous experimental studies have investigated how to alleviate ovarian tissue damage due to adnexal torsion-detorsion (TD).^[7,8] It has been established that I/R directly injures the primary organ. However, it has been reported by some researchers that I/R may also cause injury to a remote organ by initiating inflammatory and oxidative reactions in the tissues of secondary organs.^[9,10] A literature review did not reveal any study of remote organ damage induced by ovarian TD. The current study represents a contribution to the literature resources related to this condition.

> Myricetin (3, 3', 4', 5, 5', 7-hexahydroxyflavone, Myr) sources include tea, vegetables, berries, fruits, and nut.^[11,12]

 $^{[15,16]}$ Myr has been shown to have anti-inflammatory, $^{[13,14]}$ antioxidative, $^{[14,15]}$ analgesic, antitumor, $^{[16,17]}$ and antibacterial effects. $^{[18]}$

The objective of this study was to analyze the effects of Myr on ovarian and lung tissues and determine the potential to reduce oxidative damage in an ovarian TD model.

MATERIALS AND METHODS

Experimental animals and ethics approval

The present study was approved by the Atatürk University Animal Research Ethics Committee on June 28, 2018 (no: 140). The experimental animals were acquired from the university Experimental Animal Application and Research Center. The rats were housed in polypropylene cages under accepted appropriate laboratory conditions of 12-hour light/darkness, $22\pm2^{\circ}$ C temperature, and $55\pm5\%$ humidity. Standard rat feed and drinking water were provided. No feed was supplied 12 hours before the experiment, but water was accessible.

Groups and torsion-detorsion model

A total of 32 female Wistar albino rats, 220-240 g in weight, were randomly divided into 4 groups. In the sham group, anesthesia was administered, the abdominal region was shaved and cleaned, and an incision was created and closed without performing TD or administering any medication. In the ovarian torsion detorsion (OTD) group, following anesthesia, the rats were held in the dorsal horizontal position. Povidone-iodine was used as an antiseptic to disinfect the incision area. A median laparotomy incision I-2 cm in size was performed. Both ovaries, the fallopian tubes, and the ovarian arteria and veins were spun clockwise about 720° and compressed with atraumatic microvascular clamps for 3 hours. Blood flow was reestablished to create the detorsion stage by releasing the clamps. The incision region was repaired using a 3/0 silk suture. After detorsion, the lung and ovary tissues were excised. In the Myr 25 mg/kg and Myr 50 mg/kg groups, Myr (Merck KGaA, Darmstadt, Germany) was administered to the subjects intraperitoneally (IP) at a dose of 25 or 50 mg/kg 30 minutes before detorsion. The Myr dose used was based on previous research.[18,23] The TD model was then performed. Anesthesia and euthanasia of 10 mg/kg IP xylazine hydrochloride (Rompun; Bayer AG, Leverkusen, Germany) and 60 mg/kg IP ketamine (Ketalar; Pfizer, Inc., NY, NY, USA) was applied as previously described.^[20] The lungs and ovaries were removed, washed, and kept frozen for analysis.

Biochemical assessments

The total antioxidant status (TAS) and total oxidant status (TOS) were measured using Rel Assay Diagnostics kits, (Mega Tip San.Tic. Ltd. Sti., Gaziantep, Turkey). The oxidative stress index (OSI) was calculated using the formula OSI = [(TOS, µmol H2O2 equivalent L)/(TAS, mmol Trolox equivalent/L) × 10]. The superoxide dismutase (SOD) evaluation was based on the production of superoxide radicals generated by xanthine and the xanthine oxidase system, which acts with nitroblue tetrazolium to yield formazan dye.^[21] The lipid peroxidation in ovarian and lung tissue was measured by assessing the malondialdehyde (MDA) level using the thiobarbituric acid test.^[26] The activity of myeloperoxidase (MPO) in the ovarian and lung tissues were estimated according to methods described by Bradley et al.^[23]

Statistical analysis

All of the results were presented as mean \pm SEM. The results were analyzed using one-way analysis of variance and the Tukey test for pairwise comparisons of groups. Statistical significance was established at p<0.05.

RESULTS

Biochemical results of the ovarian tissue

Evaluation of ovarian tissue TAS, TOS, and OSI findings revealed that the TAS values significantly decreased following OTD induction, while the TOS and OSI values increased, reflecting oxidative stress. However, when the groups that had received treatment with 25 and 50 mg/kg of Myr were compared with the OTD group, the TAS values increased and the TOS and OSI values decreased. This result was statistically significant (p<0.05; Table 1).

In the OTD group, the MDA level and MPO activity significantly increased compared with the sham group results, and SOD activity significantly decreased. These results were significantly different in both Myr treatment groups (p<0.001; Fig. 1a-c).

Lung tissue biochemical results

All of the lung tissue data are presented as mean±SEM. Evaluation of the TAS, TOS, and OSI findings revealed that

Table I. Results of total antioxidant status, total oxidant status, and oxidative stress index levels in the ovarian tissue of all groups

Groups/Parameters	Sham	OTD	Myricetin 25 mg/kg	Myricetin 50 mg/kg
Total antioxidant status (mmol/L)	0.99±0.04	0.47±0.02*	0.83±0.03#	0.96±0.03#
Total oxidant status (µmol/L)	5.01±0.13	8.56±0.33*	5.84±0.14 [#]	5.15±0.22#
Oxidative stress index	0.51±0.02	1.80±0.07*	0.70±0.02 [#]	0.54±0.03#

*P<0.05 compared to sham group. #P<0.05 compared to OTD group. OTD: Ovarian torsion detorsion.

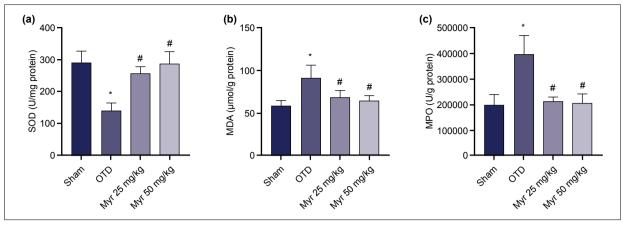

Figure1. Comparison of ovarian tissue oxidative stress results by group: (a) superoxide dismutase (SOD), (b) malondialdehyde (MDA), and (c) myeloperoxidase (MPO). *P<0.05 compared to sham group; #P<0.05 compared to ovarian torsion-detorsion (OTD) group. Myr: Myricetin.

the TAS values significantly decreased following OTD induction, while the TOS and OSI values increased and reflected oxidative stress in the lung tissue. Comparison of the groups with low and high doses of Myr treatment and the OTD group indicated that the TAS values increased and the TOS and OSI values decreased in the lung tissue of the Myr groups. This result was statistically significant (p<0.05; Table 2).

The MDA level and MPO activity observed in the lung tissue were considerably greater in the OTD group compared with the sham group, and the SOD activity was significantly lower. The results were significantly different in the Myr groups (p<0.001, Fig. 2a-c).

DISCUSSION

Although women of all age ranges may experience OT, it is most common during the premenarchal or reproductive period.^[24] OT occurs when the ovary rotates between the utero-ovarian and infundibulopelvic ligament.^[3] Conservative treatment is important to protect fertility. ^[25] Ischemia can lead to hypoxic damage. Following the detorsion phase, reperfusion results in excessive ROS production.^[1,26] When ischemic tissue is exposed to oxygen, a series of reactions take place and causes more damage than the ischemic stage.^[27] I/R causes oxidant parameters to increase and antioxidant parameters to decrease in in

Table 2. Results of total antioxidant status, total oxidant status, and oxidative stress index levels in the lung tissue of all groups						
Groups/Parameters	Sham	OTD	Myricetin 25 mg/kg	Myricetin 50 mg/kg		
Total antioxidant status (mmol/L)	1.03±0.07	0.73±0.04*	1.00±0.05#	1.03±0.05#		
Total oxidant status (µmol/L)	6.87±0.30	10.44±0.29 [*]	7.85±0.15#	7.34±0.29#		
Oxidative stress index	0.69±0.06	1.45±0.10*	0.79±0.04#	0.72±0.04#		

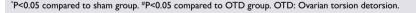

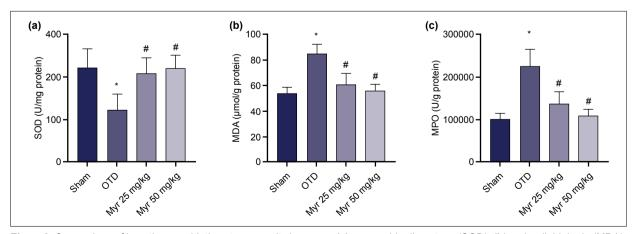

Figure2. Comparison of lung tissue oxidative stress results by group: **(a)** superoxide dismutase (SOD), **(b)** malondialdehyde (MDA), and **(c)** myeloperoxidase (MPO). *P<0.05 compared to sham group. *P<0.05 compared to ovarian torsion-detorsion (OTD) group. Myr: Myricetin.

ovarian tissue, as well as liver, brain, intestine, and heart tissue.^[28]

TOS and TAS reflect the antioxidation and oxidation balance. The TAS measurement demonstrates all antioxidant activity, while the TOS illustrates ROS.^[29,30] In this study, the administration of different doses of Myr elevated TAS levels and reduced TOS values, which suggests that Myr has a protective effect against oxidative damage.

SOD catalyzes superoxide free radical conversion into molecular oxygen and superoxide free radicals. SOD and endogenous antioxidant enzymes defuse free radicals and protect tissues.^[31] Myr has been shown to increase SOD and weaken lipopolysaccharide-induced cardiac damage.^[32] Myr has also been shown to have a cardioprotective effect in diabetic cardiomyopathy.^[33] Myr has been reported to increase SOD and catalase levels and have a mitigating effect on ochratoxin A-induced oxidative stress in the rat renal cortex.^[34] The increase in TAS and SOD levels demonstrate that Myr acts as an antioxidant molecule.

ROS affects cell membrane lipids and results in elevated toxic materials, such as MDA.^[35] MDA is an end product of lipid peroxidation and leads to cell damage through polymerization induction and the crosslinking of membrane components.^[36] MDA is important for I/R-related oxidative injury evaluation.^[37] Myr scavenges free oxygen radicals to protect against lipid peroxidation and has anti-inflammatory, anticarcinogenic, antihyperglycemic, and antiviral effects. ^[38] Myr has been reported to reduce the MDA level in an intestinal I/R injury model.^[19] Myr has diverse immunoregulatory functions, including antioxidant,^[39] and anti-inflammatory properties.^[40] It has also been observed to have a protective effect against oxidative injury in neurodegenerative disorders.^[41,42] Furthermore, it has been reported that Myr increased the level of antioxidant molecules and reduced the MDA level in a middle-cerebral artery occlusion rat model.^[43] Our results were similar to those of other studies that have found that Myr reduced the level of MDA.

Macrophages and neutrophils produce MPO, which is a catalyst in the chlorine and hydrogen peroxide reaction to create hypochlorous acid. Hypochlorous acid plays a role in hydroxyl radical formation.^[44] There are few studies investigating the relationship between Myr and MPO. As in the current study, Zhao et al.^[45] noted that Myr decreased the MPO level in an ulcerative colitis model.

CONCLUSION

This study analyzed oxidative stress in ovarian and lung tissue to investigate the potential protective effect of Myr against OTD-induced ovarian and lung injuries and found that oxidative stress was diminished with Myr treatment. Myr suppressed inflammation and oxidative stress pathways, which may provide a new molecule in the treatment of OTD. Additional studies are necessary to examine other protective mechanisms for OTD-related ovarian and lung tissue injuries.

Ethics Committee Approval

Approved by the Atatürk University Animal Research Ethics Committee (June 28, 2018; No: 140).

Peer-review

Internally peer-reviewed.

Authorship Contributions

Concept: A.T., E.E.; Design: M.C.G., F.N.E.A.; Supervision: Y.E.T., M.C.G.; Fundings: Y.E.T., F.N.E.A.; Materials: A.T., E.E.; Data: F.N.E.A., M.C.G.; Analysis: A.T., E.E., F.N.E.A.; Literature search: Y.E.T., M.C.G.; Writing: Y.E.T., F.N.E.A., A.T.; Critical revision: A.T., Y.E.T.

Conflict of Interest

None declared.

REFERENCES

- Huchon C, Fauconnier A. Adnexal torsion: a literature review. Eur J Obstet Gynecol Reprod Biol 2010;150:8–12.
- Huang C, Hong MK, Ding DC. A review of ovary torsion. Ci Ji Yi Xue Za Zhi 2017;29:143–7.
- Hibbard LT. Adnexal torsion. Am J Obstet Gynecol 1985;152:456– 61.
- Rey-Bellet Gasser C, Gehri M, Joseph JM, Pauchard JY. Is It Ovarian Torsion? A Systematic Literature Review and Evaluation of Prediction Signs. Pediatr Emerg Care 2016;32:256–61
- Yaman Tunc S, Agacayak E, Goruk NY, Icen MS, Turgut A, Alabalik U, et al. Protective effects of honokiol on ischemia/reperfusion injury of rat ovary: an experimental study. Drug Des Devel Ther 2016;10:1077–83.
- Zimmerman BJ, Granger DN. Reperfusion injury. Surg Clin North Am 1992;72:65–83.
- Kart A, Cigremis Y, Ozen H, Dogan O. Caffeic acid phenethyl ester prevents ovary ischemia/reperfusion injury in rabbits. Food Chem Toxicol 2009;47:1980–4.
- Türk E, Karaca İ, Ozcinar E, Celebiler A, Aybek H, Ortac R, et al. The effect of hypothermia on adnexal torsion/detorsion injury in a rat ovary model. J Pediatr Surg 2015;50:1378–81.
- Oguz A, Kapan M, Kaplan I, Alabalik U, Ulger BV, Uslukaya O, et al. The effects of sulforaphane on the liver and remote organ damage in hepatic ischemia-reperfusion model formed with pringle maneuver in rats. Int J Surg 2015;18:163–8.
- Sahna E, Türk G, Atessahin A, Yilmaz S, Olmez E. Remote organ injury induced by myocardial ischemia and reperfusion on reproductive organs, and protective effect of melatonin in male rats. Fertil Steril 2007;88:188–92.
- Ross JA, Kasum CM. Dietary flavonoids: bioavailability, metabolic effects, and safety. Annu Rev Nutr 2002;22:19–34.
- Jung HY, Lee D, Ryu HG, Choi BH, Go Y, Lee N, et al. Myricetin improves endurance capacity and mitochondrial density by activating SIRT1 and PGC-1α. Sci Rep 2017;7:6237.
- Wang SJ, Tong Y, Lu S, Yang R, Liao X, Xu YF, et al. Anti-inflammatory activity of myricetin isolated from Myrica rubra Sieb. et Zucc. leaves. Planta Med 2010;76:1492–6.
- Ekinci Akdemir FN, Yildirim S, Kandemir FM, Gülçin İ, Küçükler S, Sağlam YS, et al. The effects of casticin and myricetin on liver damage induced by methotrexate in rats. Iran J Basic Med Sci 2018;21:1281–8.
- Wang B, Zhong Y, Gao C, Li J. Myricetin ameliorates scopolamine-induced memory impairment in mice via inhibiting acetylcholinesterase and down-regulating brain iron. Biochem Biophys Res Commun 2017;490:336–42.
- 16. Godse S, Mohan M, Kasture V, Kasture S. Effect of myricetin on

blood pressure and metabolic alterations in fructose hypertensive rats. Pharm Biol 2010;48:494–8.

- Ma Z, Wang G, Cui L, Wang Q. Myricetin Attenuates Depressant-Like Behavior in Mice Subjected to Repeated Restraint Stress. Int J Mol Sci 2015;16:28377–85.
- Silva LN, Da Hora GCA, Soares TA, Bojer MS, Ingmer H, Macedo AJ, et al. Myricetin protects Galleria mellonella against Staphylococcus aureus infection and inhibits multiple virulence factors. Sci Rep 2017;7:2823.
- Sun Y, Lian M, Lin Y, Xu B, Li Y, Wen J, et al. Role of p-MKK7 in myricetin-induced protection against intestinal ischemia/reperfusion injury. Pharmacol Res 2018;129:432–42.
- Ekinci Akdemir FN, Yildirim S, Kandemir FM, Tanyeli A, Kucukler S, Bahaeddin Dortbudak M. Protective effects of gallic acid on doxorubicin-induced cardiotoxicity; an experimantal study. Arch Physiol Biochem 2019:1–8.
- Sun Y, Oberley LW, Li Y. A simple method for clinical assay of superoxide dismutase. Clin Chem 1988;34:497–500.
- Ohkawa H, Ohishi N, Yagi K. Assay for lipid peroxides in animal tissues by thiobarbituric acid reaction. Anal Biochem 1979;95:351–8.
- Bradley PP, Priebat DA, Christensen RD, Rothstein G. Measurement of cutaneous inflammation: estimation of neutrophil content with an enzyme marker. J Invest Dermatol 1982;78:206–9.
- Eser A, Hizli D, Haltas H, Namuslu M, Kosus A, Kosus N, et al. Effects of curcumin on ovarian ischemia-reperfusion injury in a rat model. Biomed Rep 2015;3:807–13.
- Taskin O, Birincioglu M, Aydin A, Buhur A, Burak F, Yilmaz I, et al. The effects of twisted ischaemic adnexa managed by detorsion on ovarian viability and histology: an ischaemia-reperfusion rodent model. Hum Reprod 1998;13:2823–7.
- McCord JM. Oxygen-derived free radicals in postischemic tissue injury. N Engl J Med 1985;312:159–63.
- 27. Grace PA. Ischaemia-reperfusion injury. Br J Surg 1994;81:637-47.
- Kisaoglu A, Borekci B, Yapca OE, Bilen H, Suleyman H. Tissue damage and oxidant/antioxidant balance. Eurasian J Med 2013;45:47–9.
- Rabus M, Demirbağ R, Sezen Y, Konukoğlu O, Yildiz A, Erel O, et al. Plasma and tissue oxidative stress index in patients with rheumatic and degenerative heart valve disease. Turk Kardiyol Dern Ars 2008;36:536–40.
- Erel O. A new automated colorimetric method for measuring total oxidant status. Clin Biochem 2005;38:1103–11.
- Arosio B, Gagliano N, Fusaro LM, Parmeggiani L, Tagliabue J, Galetti P, et al. Aloe-Emodin quinone pretreatment reduces acute liver injury induced by carbon tetrachloride. Pharmacol Toxicol 2000;87:229–33.
- Zhang N, Feng H, Liao HH, Chen S, Yang Z, Deng W, et al. Myricetin attenuated LPS induced cardiac injury in vivo and in vitro.

Phytother Res 2018;32:459-70.

- Liao HH, Zhu JX, Feng H, Ni J, Zhang N, Chen S, et al. Myricetin Possesses Potential Protective Effects on Diabetic Cardiomyopathy through Inhibiting IκBα/NFκB and Enhancing Nrf2/HO-1. Oxid Med Cell Longev 2017;2017:8370593.
- El-Haleem MR, Kattaia AA, El-Baset SA, Mostafa Hel S. Alleviative effect of myricetin on ochratoxin A-induced oxidative stress in rat renal cortex: histological and biochemical study. Histol Histopathol 2016;31:441–51.
- Sozer S, Diniz G, Lermioglu F. Effects of celecoxib in young rats: histopathological changes in tissues and alterations of oxidative stress/antioxidant defense system. Arch Pharm Res 2011;34:253–9.
- Girotti AW. Lipid hydroperoxide generation, turnover, and effector action in biological systems. J Lipid Res 1998;39:1529–42.
- Laganà AS, Sofo V, Salmeri FM, Palmara VI, Triolo O, Terzić MM, et al. Oxidative Stress during Ovarian Torsion in Pediatric and Adolescent Patients: Changing The Perspective of The Disease. Int J Fertil Steril 2016;9:416–23.
- Devi KP, Rajavel T, Habtemariam S, Nabavi SF, Nabavi SM. Molecular mechanisms underlying anticancer effects of myricetin. Life Sci 2015;142:19–25.
- Mendes V, Vilaça R, de Freitas V, Ferreira PM, Mateus N, Costa V. Effect of myricetin, pyrogallol, and phloroglucinol on yeast resistance to oxidative stress. Oxid Med Cell Longev 2015;2015:782504.
- Majid M, Khan MR, Shah NA, Ul Haq I, Farooq MA, Ullah S, et al. Studies on phytochemical, antioxidant, anti-inflammatory and analgesic activities of Euphorbia dracunculoides. BMC Complement Altern Med 2015;15:349.
- Laabich A, Manmoto CC, Kuksa V, Leung DW, Vissvesvaran GP, Karliga I, et al. Protective effects of myricetin and related flavonols against A2E and light mediated-cell death in bovine retinal primary cell culture. Exp Eye Res 2007;85:154–65.
- Shimmyo Y, Kihara T, Akaike A, Niidome T, Sugimoto H. Three distinct neuroprotective functions of myricetin against glutamateinduced neuronal cell death: involvement of direct inhibition of caspase-3. J Neurosci Res 2008;86:1836–45.
- Sun L, Xu P, Fu T, Huang X, Song J, Chen M, et al. Myricetin against ischemic cerebral injury in rat middle cerebral artery occlusion model. Mol Med Rep 2018;17:3274–80.
- Van Antwerpen P, Boudjeltia KZ, Babar S, Legssyer I, Moreau P, Moguilevsky N, et al. Thiol-containing molecules interact with the myeloperoxidase/H2O2/chloride system to inhibit LDL oxidation. Biochem Biophys Res Commun 2005;337:82–8.
- Zhao J, Hong T, Dong M, Meng Y, Mu J. Protective effect of myricetin in dextran sulphate sodium-induced murine ulcerative colitis. Mol Med Rep 2013;7:565–70.

Mirisetin Over Torsiyonu Detorsiyon ile indüklenmiş Over ve Akciğer Hasarlarını Azaltır: Biyokimyasal Bir Çalışma

Amaç: Sıçanlarda oluşturulan iki taraflı over torsiyon distorsiyon modelinin neden olduğu over ve akciğer hasarı üzerine mirisetin'in olası yararlı etkilerinin araştırılması planlandı.

Gereç ve Yöntem: Otuz iki adet Wistar-Albino dişi sıçan rastgele dört gruba ayrıldı. Bu araştırmanın grupları, sham, over torsiyon detorsiyon, Myr/25 (25 mg/kg dozda mirisetin+torsiyon detorsiyon) ve Myr/50 (50 mg/kg dozda mirisetin+torsiyon detorsiyon) olarak tasarlandı.

Bulgular: TOS, MDA, OSI seviyeleri ve MPO aktivitesi, hem over hem de akciğer dokuları için, over torsiyon detorsiyon grubunda sham grubuna göre anlamlı olarak arttı. Bununla birlikte, over torsiyon detorsiyon grubunda SOD aktivitesi ve TAS değeri azaldı. Bunun aksine, Myr/25 ve Myr/50 gruplarında mirisetin tedavisi nedeniyle MPO aktivitesi, TOS, OSI ve MDA seviyeleri azalırken SOD aktivitesinin anlamlı olarak artmıştır.

Sonuç: Sonuç olarak, sıçanlarda over torsiyon detorsiyonunun neden olduğu over ve akciğer dokusu hasarına karşı korumada mirisetin uygulamasının etkili olduğu belirlendi.

Anahtar Sözcükler: Akciğer; mirisetin; over; over torsiyon detorsiyonu; sıçan.